







Adenosquamous Carcinoma

Pearls

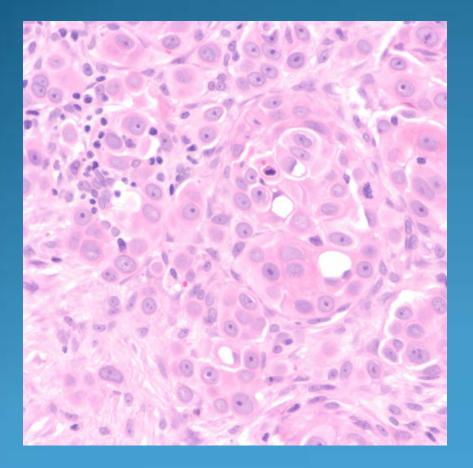

- Malignant squamous epithelial cells with intercellular bridges
- Ductal differentiation with intracytoplasmic vacuoles
- Confirm with mucin stains
- DDX: Microcystic adnexal carcinoma, acantholytic SCC